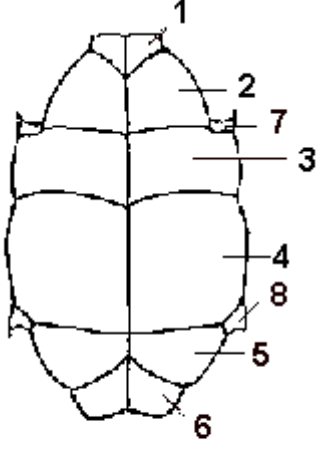
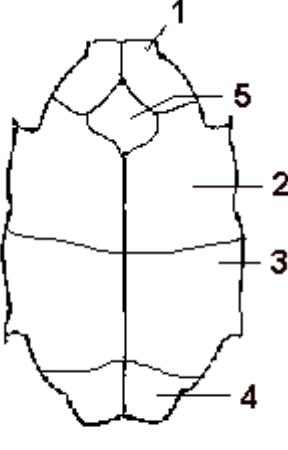


Anatomie de la tortue Ecailles et plaques osseuses

Version du 16/02/2008

Plastron

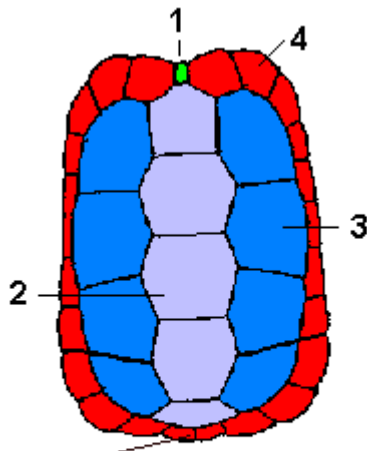
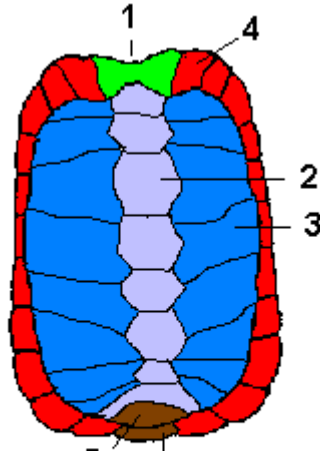
 <p style="text-align: center;">Plastron Ecailles</p>	 <p style="text-align: center;">Plastron Plaques osseuses</p>
Ecailles du plastron	Plaques du plastron
1	1
2	2
3	3
4	4
5	5
6	
7	
8	
Gulaires	Epiplastron
Humérales	Hyoplastron
Pectorales	Hypoplastron
Abdominales	Xiphiplastron
Fémorales	Entoplastron
Anales	
Axillaires	
Inguinales	



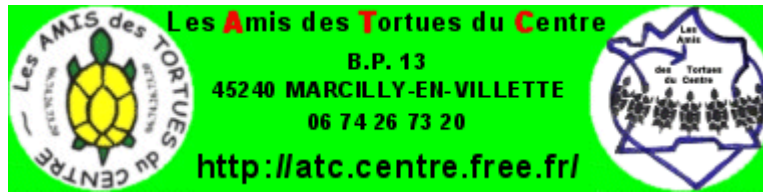

Anatomie de la tortue Ecailles et plaques osseuses

Version du 16/02/2008

Dossière

 <p style="text-align: center;">Dossière Ecailles</p>	 <p style="text-align: center;">Dossière Plaques osseuses</p>
Ecailles de la dossière	Plaques de la dossière
1	1
2	2
3	3
4	4
5	5
	6